4

Eadem Matrix Conchitarum minorum præcedentium subflavescentis.



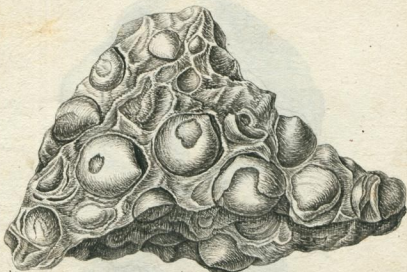

Conchites valvis æqualibus æquilateris laxis medicis à cardine ad oram magis elongatus canereus S. Gallensis.

